

症例2

【患者】60代 女性

【検体】腹水

【臨床情報】乳癌術後(12年前)、
右腹壁腫瘍(乳癌転移、2年前)、
腹水貯留(1500ml)

【血液データ】WBC	6820/ μ L
RBC	313万/ μ L↓
Hb	10.3g/dL↓
CRP	1.27mg/dL↑
CA15-3	288.8U/mL↑
NCC-ST439	2.5U/mL以下
CEA	2.6ng/mL



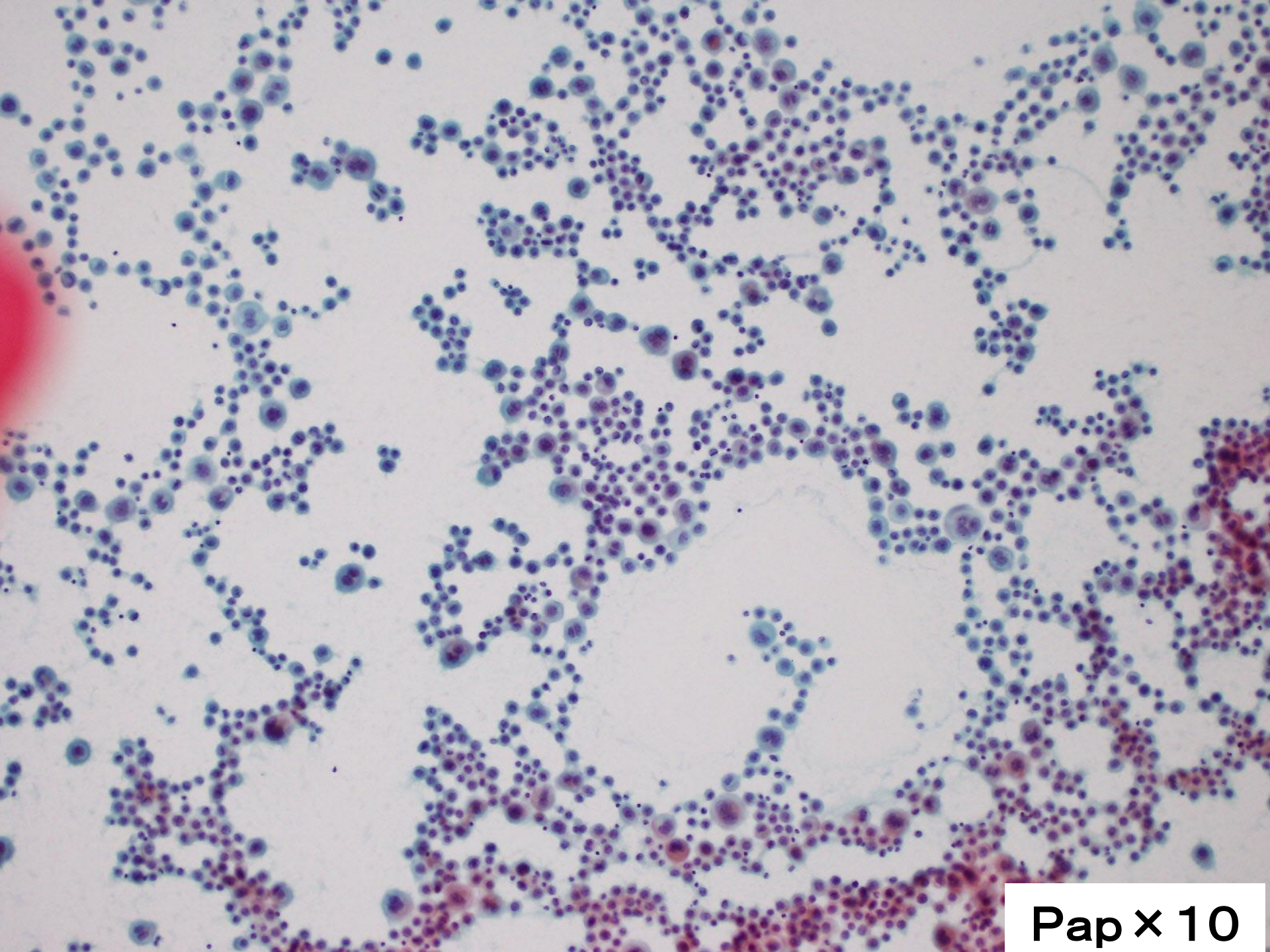

Pap x 10



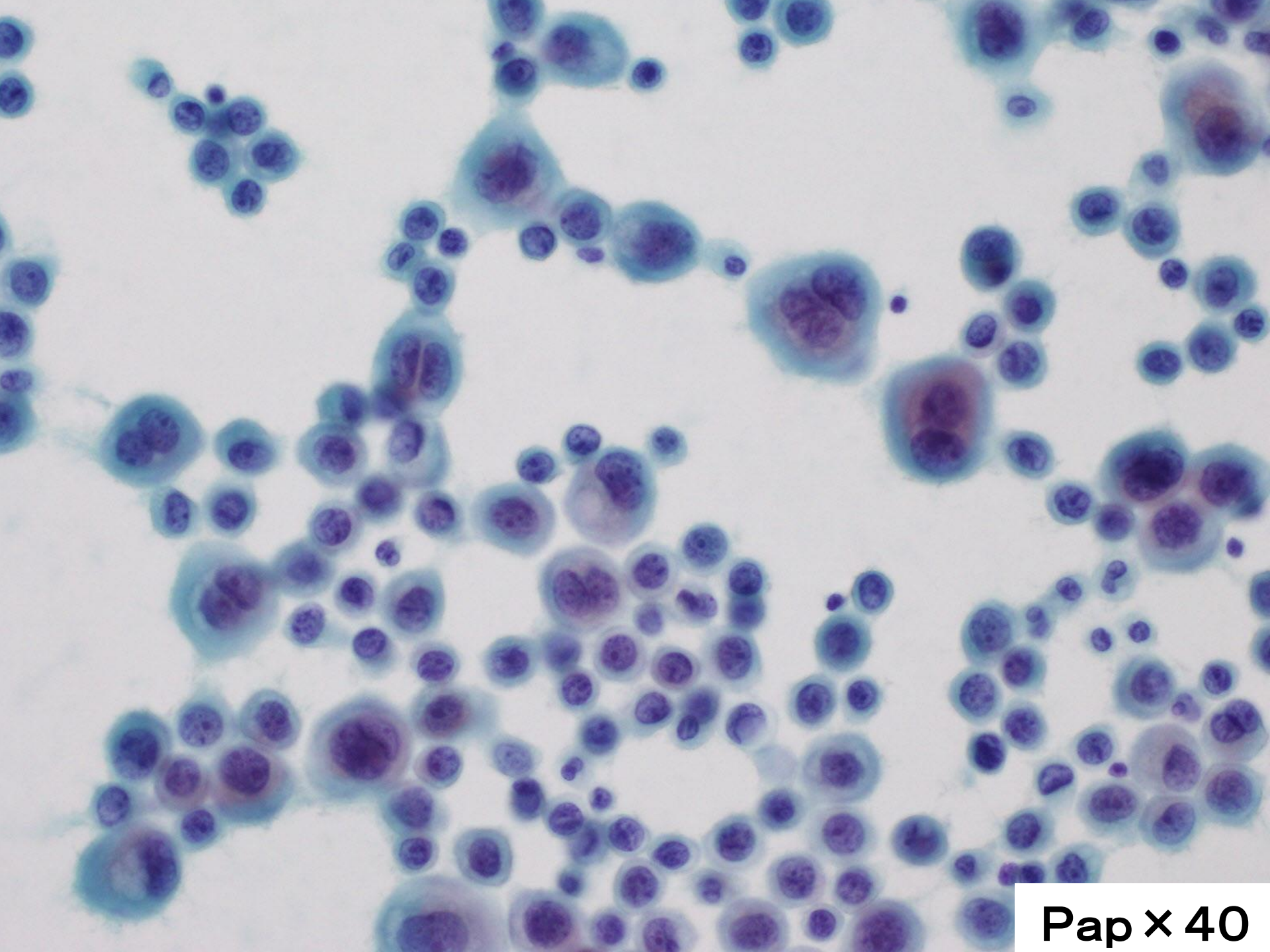

Pap x 40



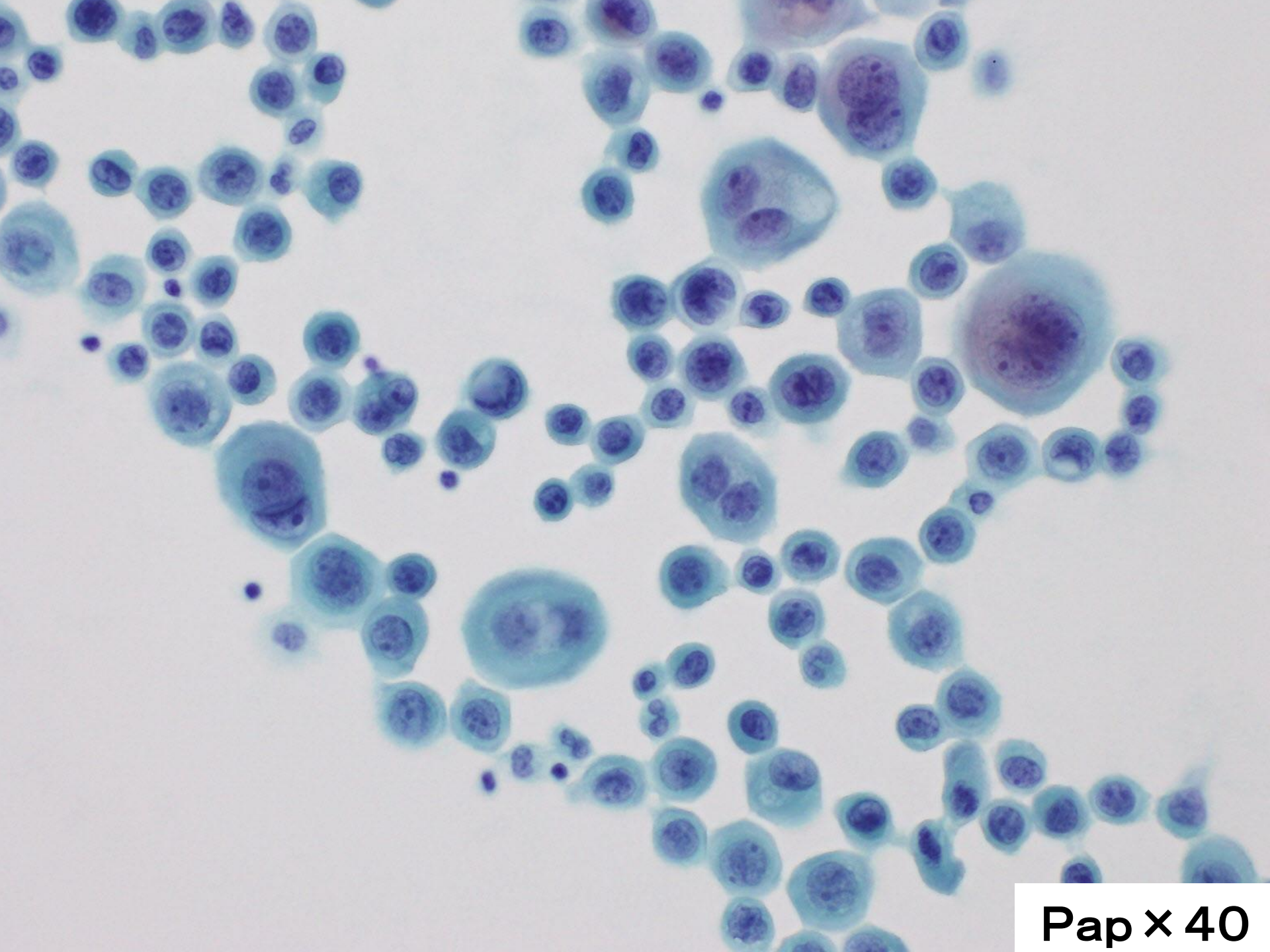

Pap x 40



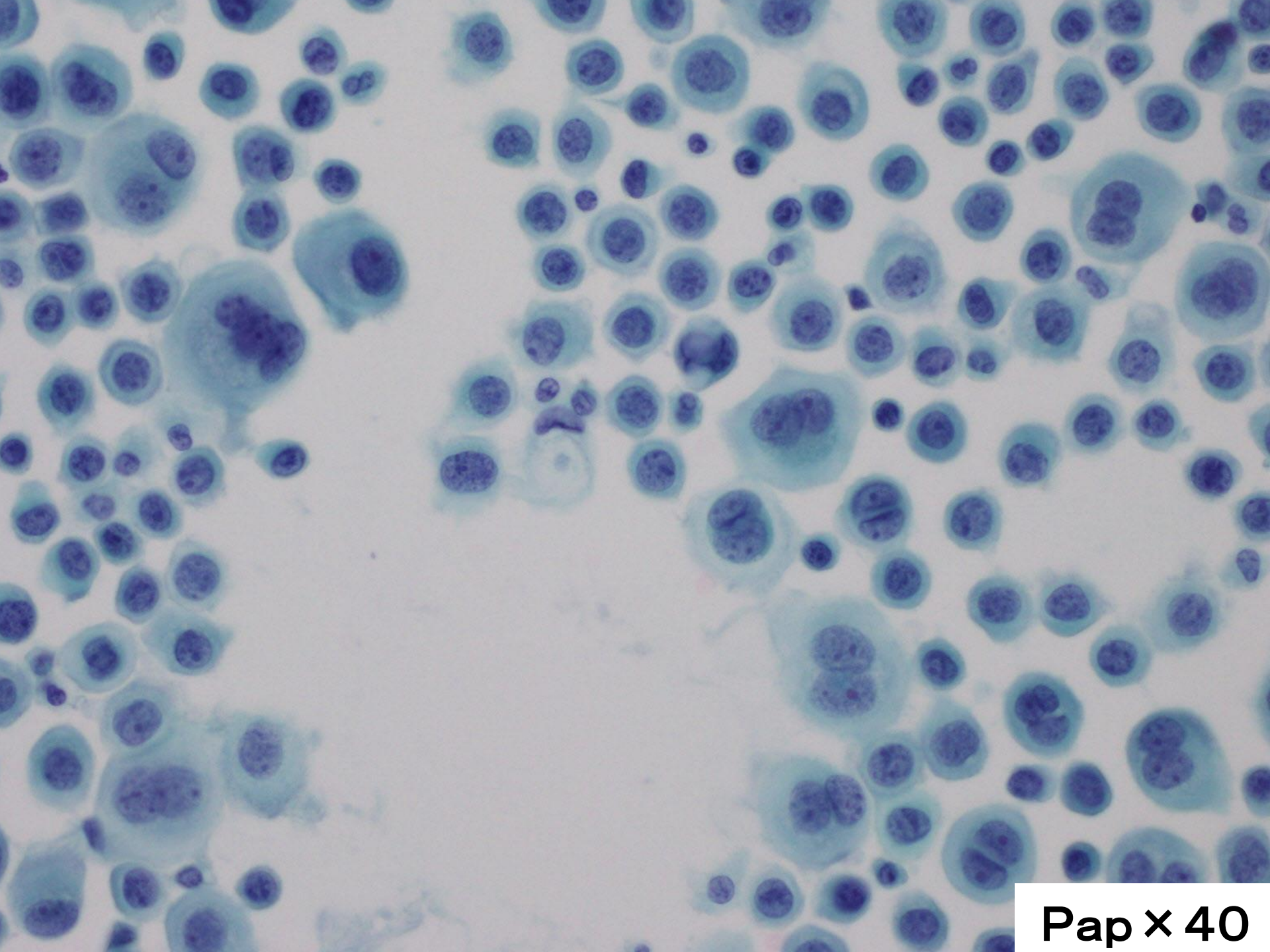

Pap x 40



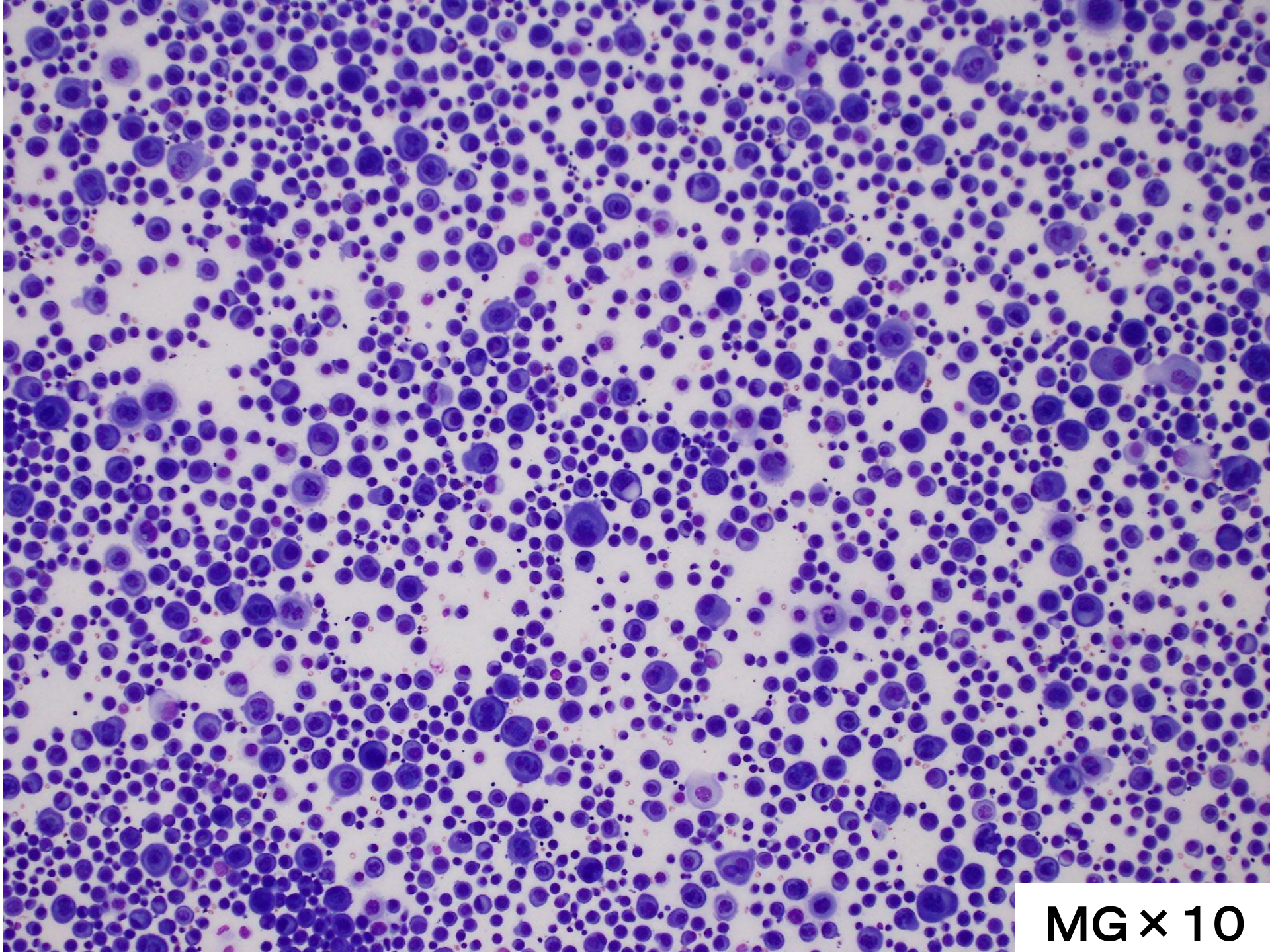

MG x 10



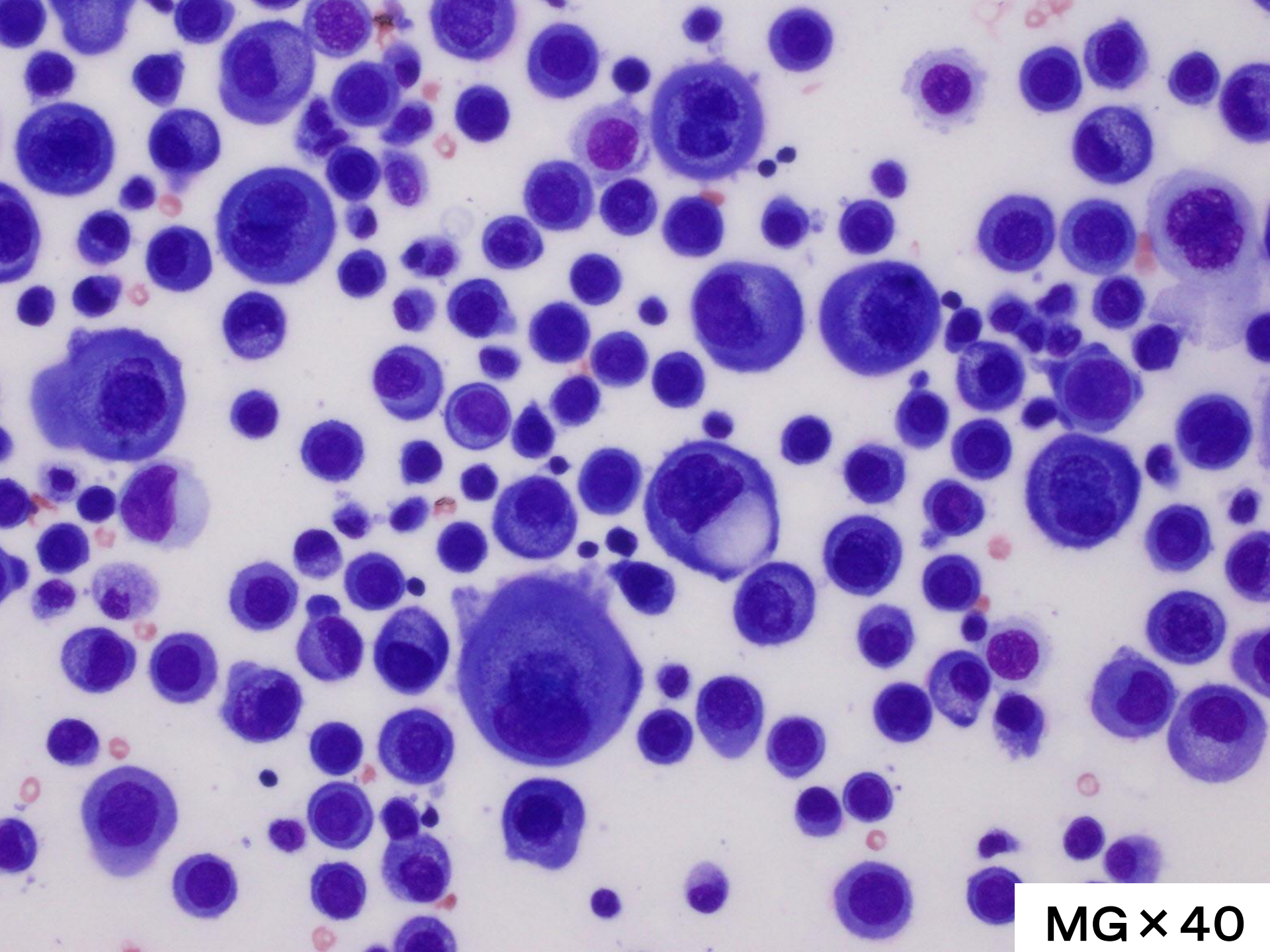

MG × 40