

症例2 乳腺穿刺吸引細胞診

済生会呉病院 河野雄一

症例 2

【検体】 乳腺穿刺吸引細胞診

【年齢、性別】 80歳代 女性

【臨床経過】

右乳腺C領域に3cm大の腫瘤を自覚したため受診
当日、穿刺吸引細胞診施行

- 写真

Papanicolaou 100倍 2枚

Papanicolaou 400倍 2枚

Giemsa 100倍

Giemsa 400倍



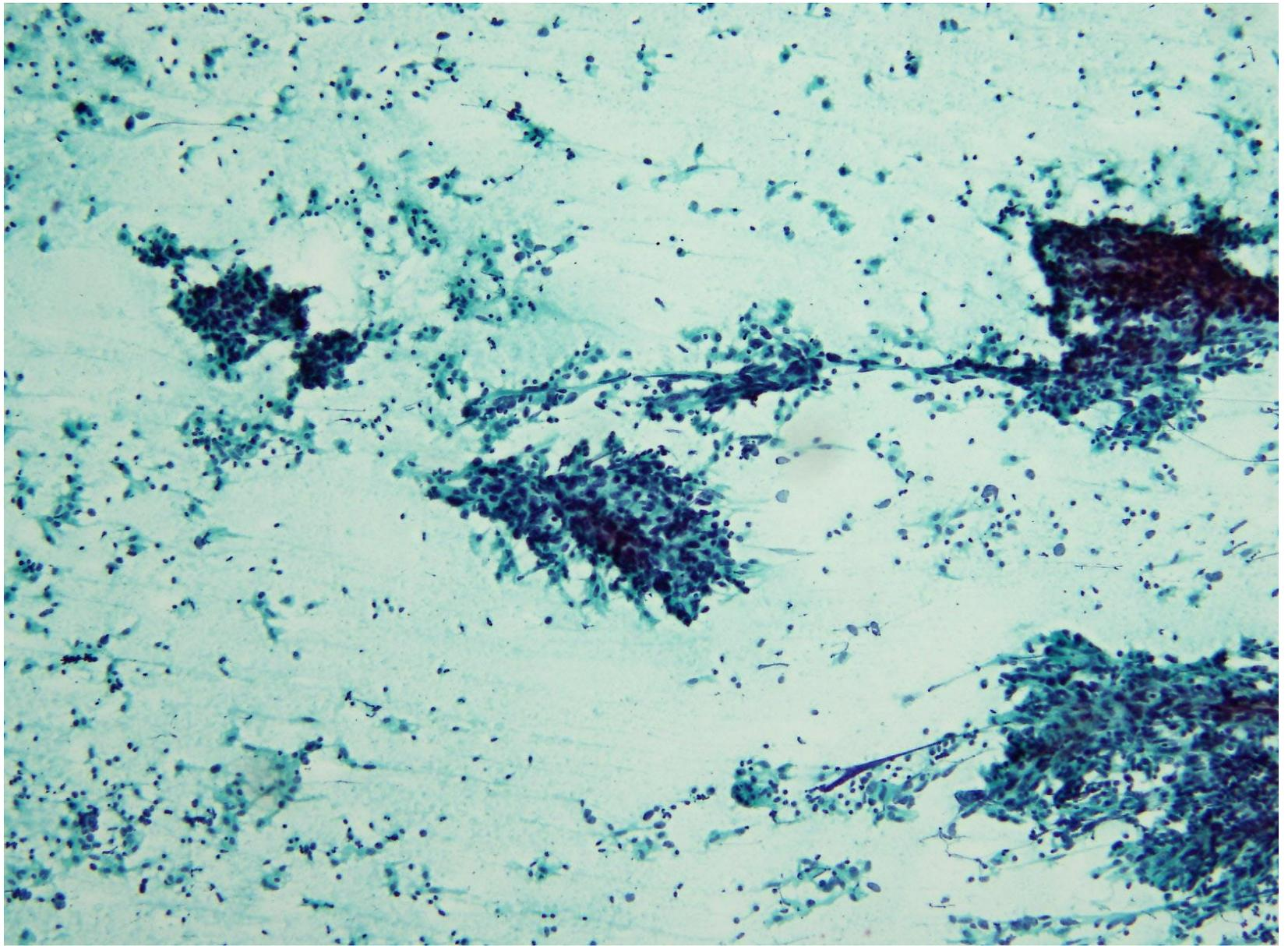

Papanicolaou 100倍



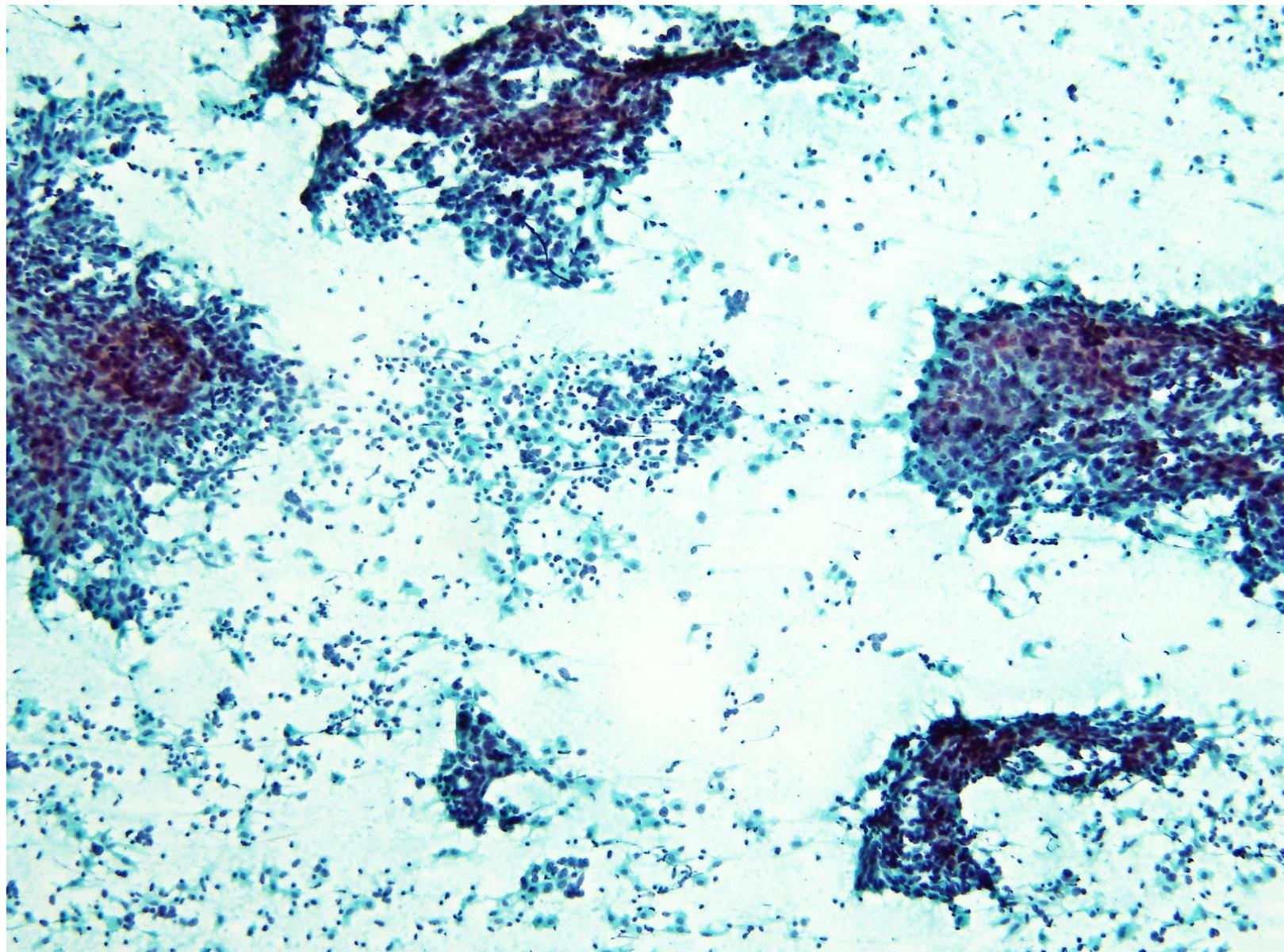

Papanicolaou 100倍



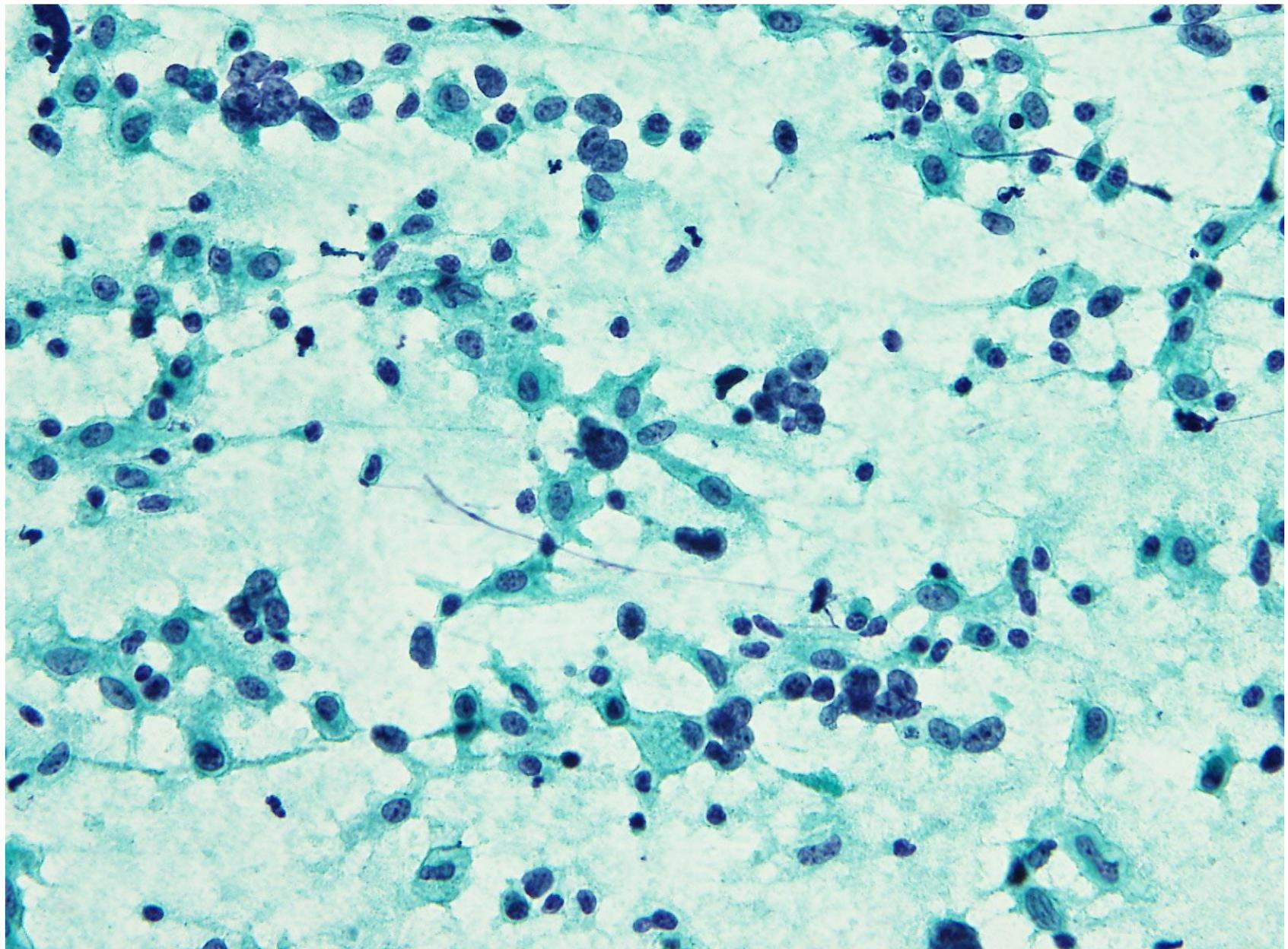

Papanicolaou 400倍



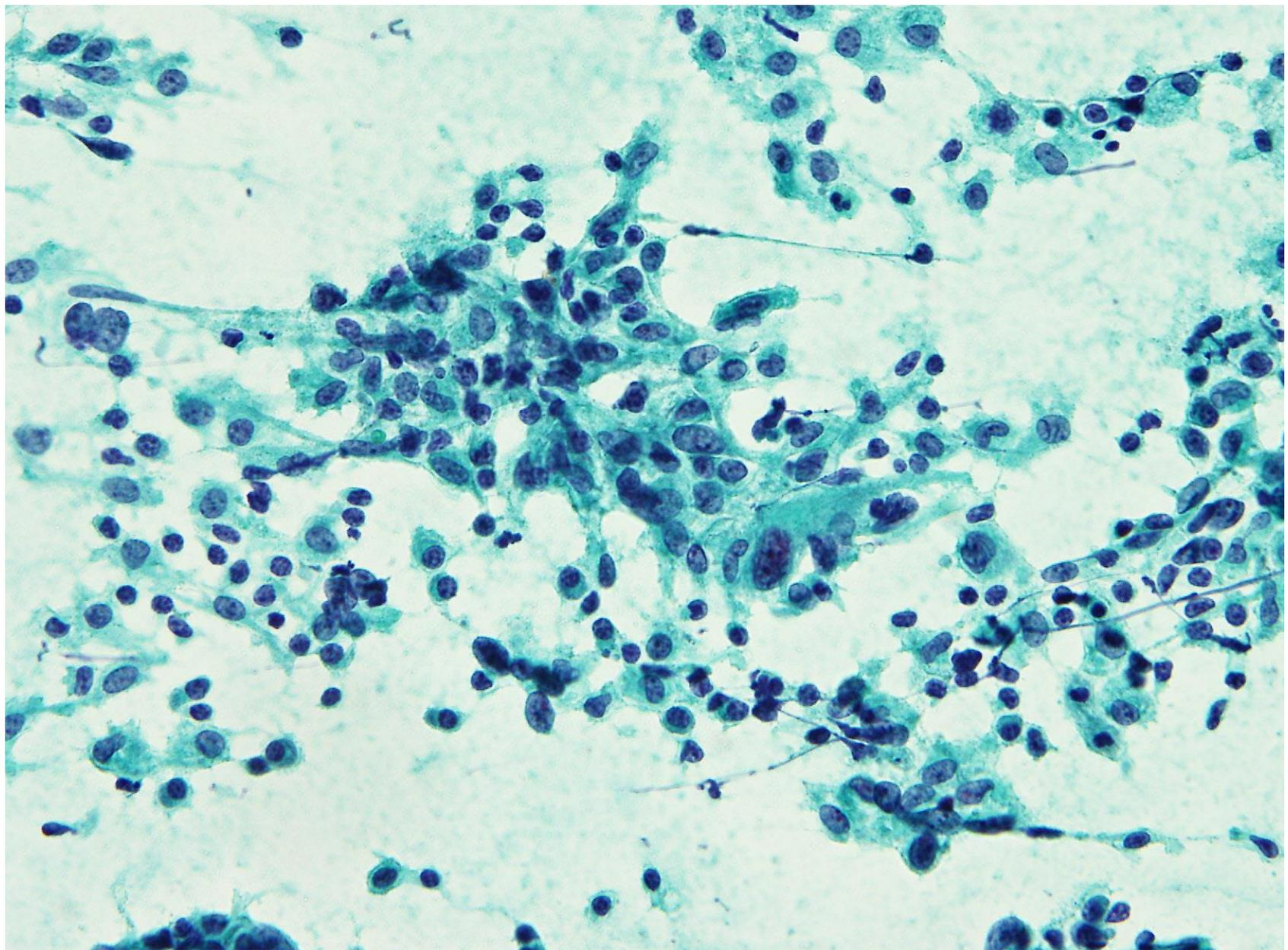

Papanicolaou 400倍



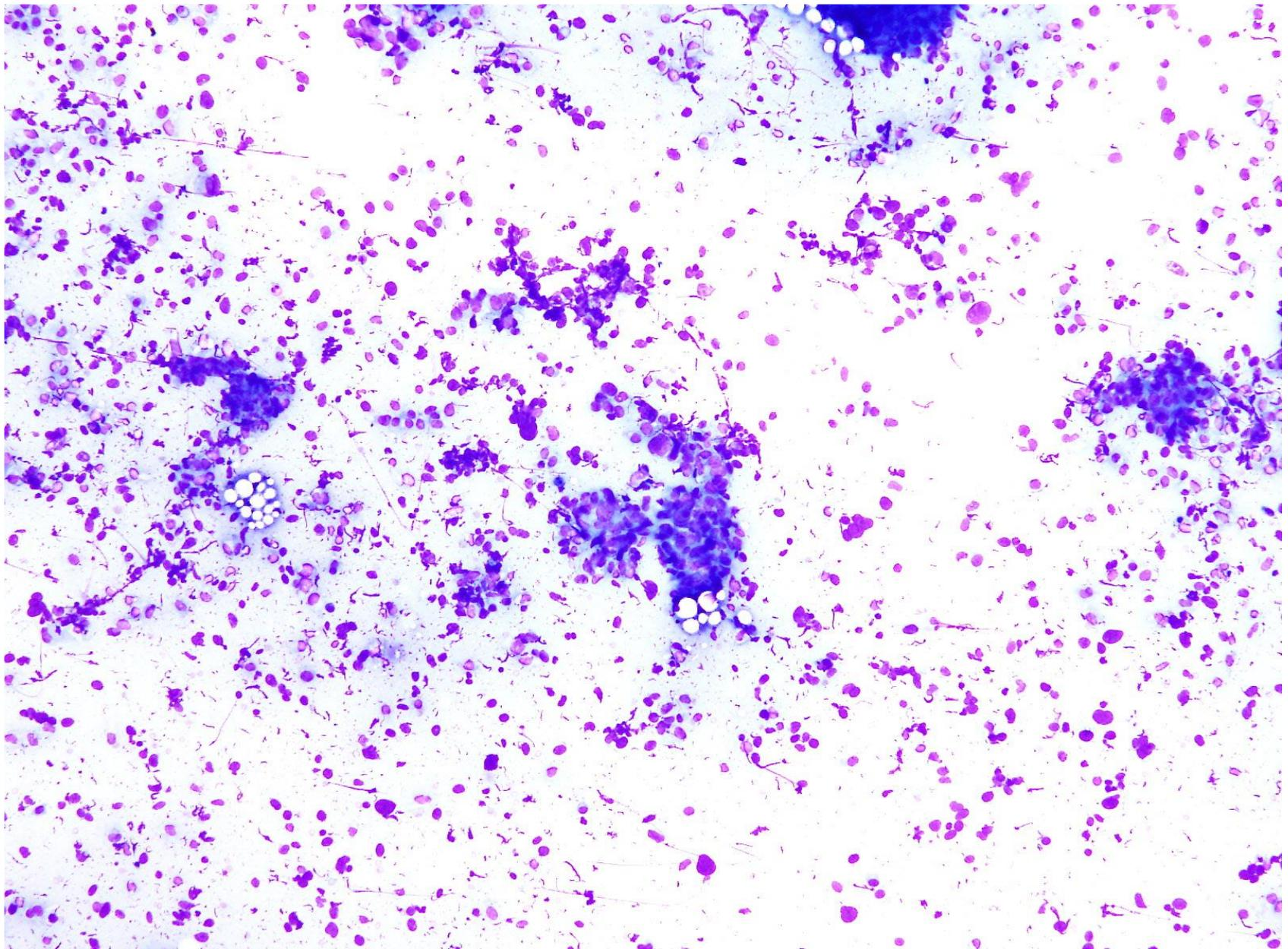

Giemsa 100倍



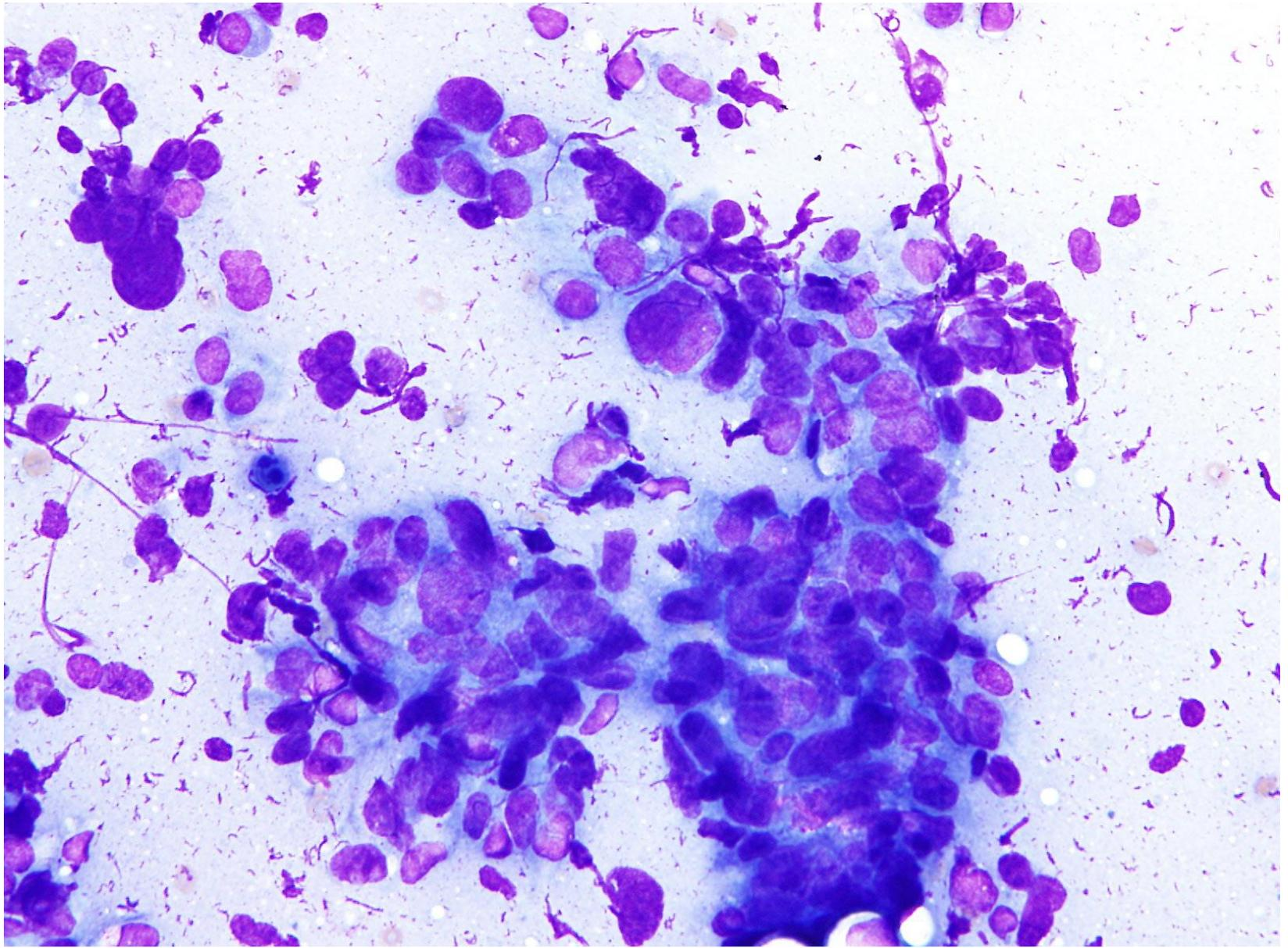

Giemsa 400倍